

ISSN : 3107 - 4308

EMERGING TRENDS IN DIGITAL TRANSFORMATION



Published By :
D3 Publishers

**VOLUME-1 ISSUE-1,
INAUGURAL EDITION**



AUTOMATED BRAIN TUMOR SEGMENTATION FROM MRI SCANS USING ADVANCED DEEP LEARNING TECHNIQUES

^{#1}Garige Anil Kumar, Research Scholar,
School of CS & AI,
SR University, Warangal.

^{#2}Dr. Balajee Maram, Supervisor,
School of CS & AI,
SR University, Warangal.

Corresponding Author: 2403c50012@sru.edu.in

ABSTRACT: Magnetic resonance imaging (MRI) is distinguished in the assessment of brain malignancies for its noninvasive nature and exceptional clarity of soft tissues. Substantial progress in computer-assisted segmentation over the past decade has facilitated automated solutions, diminishing the need on labor-intensive, manual techniques. Timely identification of brain tumors presents the potential to identify healthy individuals and enhance treatment efficacy. Deep learning, a significant advancement in medical imaging, enables the precise differentiation of cancers from extensive MRI datasets. This research examines the evolution of deep learning architectures and their utilization in the management of brain injuries. It emphasizes advancements in efficiency, velocity, and the technology's unique attributes. Our objective is to provide therapeutic options for early cancer detection and individualized treatment by evaluating the present state and predicting future advancements.

KEYWORDS: MRI, Deep Learning, Brain Tumor Segmentation

1. INTRODUCTION

Magnetic resonance imaging (MRI) is essential for studying brain structure because it produces high-resolution, noninvasive pictures of soft tissues. Brain imaging with MRI is considered superior, although other methods, such as CT and PET scans, can also shed light on the brain's inner workings. For the sake of this inquiry, only magnetic resonance imaging (MRI) will be considered.

Brain disorders like Alzheimer's, epilepsy, schizophrenia, MS, cancer, and infectious diseases have all been studied by quantitative magnetic resonance imaging. Neurological disorders such as multiple sclerosis, epilepsy, Alzheimer's disease, and schizophrenia can be diagnosed and treated by analyzing brain tissue samples for abnormalities. Brain tissue loss and reward processing have certain parallels. Researchers can evaluate changes in specific brain areas over time by segmenting MRI data chronologically.

The capacity to differentiate between normal and abnormal tissue is crucial for many medical tasks, including radiation protocol development, postoperative assessment, surgical planning, and diagnosis. Qualitative assessments of the spatial and temporal characteristics of both healthy and diseased structures are commonly used in clinical research. The effects of treatment on healthy and unhealthy subjects are compared in these research. Quantitative magnetic resonance imaging (MRI) is useful for the diagnosis and study of neurological disorders.

Segmentation is crucial for quantitative image analysis. Only by using two-dimensional voxels can a three-dimensional space be detected. Examining in-vivo images by hand is a typical approach to determining their quality. However, structural analysis must be carried

out with great precision. Human mistake is a real possibility with this procedure, and it takes a long time and a lot of manual labor. We need automated job decomposition methods to match the precision and accuracy of human evaluators. increased capacity for spatial, dimensional, physiological, and functional imaging assessment. What this means is that there is an increasing amount of high-quality medical imaging data.

Development tools are required to create or update resources in order to access these enormous knowledge libraries. Knowledge processing machines might potentially foretell the future by analyzing massive databases and applying machine learning algorithms. These tactics have applications in healthcare.

In order to identify malignant regions and distinguish them from healthy white and gray matter, conventional machine learning methods can be used to MRI brain data. Scientific and technical investigations led to the development of image segmentation. Conventional machine learning methods struggle with generalization. Despite advancements in medical imaging, automating the segmentation of brain structures and the identification of anomalies is still a significant challenge. The extent of the disease, imaging mistakes, MRI parameters, brain geometry, and other similar factors are major contributors to this issue.

Deep learning can improve machine learning for Latin and Greek. The capacity to autonomously extract features in quantitative brain MRI analysis means that it may generate imaging characteristics that are not predicted.

Computers can detect tiny, spherical lung tumors and thoracic injuries in medical images by using deep learning. With the help of AI, medical conditions can be identified. The paper delves into advanced deep learning approaches that can be used to evaluate brain MRI scans. Several chapters delve further into this topic. Investigating a topic thoroughly uncovers new, game-changing information.

Overall, glioma patients have a better prognosis when diagnosed early. Neuroimaging studies such as CT, SPECT, PET, MRS, and MRI help detect brain malignancies by revealing the size, location, and metabolic activity of lesions. This process yields a plethora of data pertaining to brain tumors.

Magnetic resonance imaging (MRI) is superior to other methods for localizing diseased areas and detecting soft tissue. Magnetic resonance imaging (MRI) is a powerful tool for the early detection of brain tumors. When used to living organisms, magnetic resonance imaging (MRI) poses no danger. Images are produced when cells are stimulated by radiation frequency bursts. The use of magnetic fields is commonplace in tissue treatment.

The durations of stimulation and repetition vary between MRI sequences. Using MRI's one-of-a-kind tissue insights, doctors are able to better understand the body's architecture and pinpoint cancerous subregions. Neuroimaging modalities such as T1, T2, T1-Gd, and FLAIR can detect glioblastoma (Figure 1). FLAIR alleviates discomfort caused by fluids, and T1-Gd helps with precise diagnosis. To portray the three-dimensional volume of the brain, 150 two-dimensional MRI scans are used. The dimensions and characteristics of the picture are decided by the gadget. By combining three instances of grain quality diagnostics, computer systems become more intelligent and competent.

With T1, we can see normal tissue, and with T2, we can see edema.

The tumor margins can be more easily identified with T1-Gd imaging due to the tumor

tissue's robust response to intravenous gadolinium ions. In large parts of the tumor's interior, the necrotic unit link might not exist. Several things set it apart from the unit field. Eliminating minute water signals from flare images considerably improves the detection of CSF edema. In order to preserve healthy tissue while eliminating dangerous cells, surgeons typically cut tumors into thirds while treating them.

Surgical procedures for brain lesions involve dissection, dividing, and classifying them. Organs like the heart and lungs that aren't working, cells that aren't moving, and larger organs are all parts of these tissues.

The tumor cells are extracted from the CSF, white matter, and gray matter by means of dissection. It is common practice to meticulously annotate and segregate multimodal MRI scans. However, dissecting a book or guide requires a significant investment of time.

The development of more efficient automated methods to achieve this objective is underway. These treatments will impair the material's integrity. A growing number of individuals are taking note. When it comes to simplifying complex procedures, deep learning is truly exceptional.

In Section 2, a concise overview of image categorization for brain tumors is provided. In Chapter 3, we take a look at some of the latest deep learning applications. We are now assessing deep learning approaches. The last step is to evaluate and enhance the existing level of expertise.

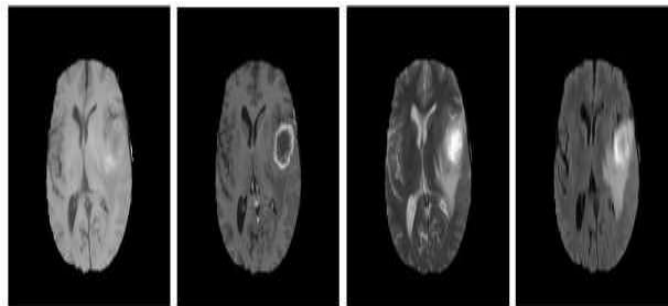

Fig.1. Four MRI scans reveal high-grade gliomas. Tumor burden is found in all quantiles. Begin with T1.

For this investigation, the researchers used T1-Gd, T2-weighted, and fluid-attenuated inversion recovery imaging techniques. Visualizations powered by data using BRATS

2. METHODS FOR BRAIN TUMOR IMAGE SEGMENTATION

Brain tumors can metastasize in three ways: partially, automatically, or manually. Sorting according to the degree of interpersonal contact required.

Manual Segmentation Methods

The attending physician is required to perform a comprehensive evaluation using MRI results, anatomical knowledge, and physiological comprehension. By utilizing tissue slices, radiologists are able to generate multiple cross-sectional pictures. The doctor can use these images to better understand the tumor's margins and determine the optimal treatment plan. In order to thoroughly examine assigned readings, lecture notes, and academic journals, doctors need dedicated study time and formal education. When using this categorization approach, you should be aware of the huge margin of error. Increasingly mechanized processes make use of ever-smaller components of dictionaries and manuals.

Semi-Automatic Segmentation Methods

Humans are required to assess and initiate semi-automatic procedures. Originating ROIs at the initial tumor size is a common practice. simplifies the process of developing software for robots. It is possible to apply a number of pre-processing techniques to pictures. The configuration of automatic algorithms allows them to be modified and annotated in order to get the desired outcome. How does the procedure make you feel? You can use the data to either do it again or change it.

Hamamci et al. (year) created a semi-automatic "Tumor Cut" segmentation method to find the largest possible tumor diameter in magnetic resonance imaging (MRI) scans. Seeded tumor segmentation based on CA is repeated after the preliminary stage. Both versions use user-supplied tumor seeds and background seeds, although the first one is more advanced. When you say "cancer," be as specific as possible. T1-Gd, FLAIR, and T1-MRI scans can all be done with the same technique. It is possible to determine the tumor volume by integrating the outcomes of various methods.

A computer writes the tale of Anearin. To make a study more rigorous, divide it into smaller, easier-to-manage segments. Brain regions can be structured and educated to avoid disease. The progression of neurological diseases is very similar to many parts of machine learning. This method employs a plethora of digitized MRI scans of the brain to train algorithms for machine learning. A formal agreement and a strategy for handling conflicts and other problems should be in place within the company immediately. Before surgery, all of a patient's voxels are sorted according to the types of tissues they may have. To create voxels, one uses numerical values and object parameters. Following training, Support Vector Machine models utilise these characteristics. Support Vector Machines (SVMs) are used to classify the many types of tissues present in the image. Moderate doses of the natural mechanism that generates brain cancer are more effective than manual approaches. You can achieve your goals by implementing these strategies. On the other hand, reviewers and customers could have different views on these approaches. When symptoms of a neurological condition develop, they build up until they reach the visual center of the brain.

Fully Automatic Segmentation Methods

Regular cell division is observed in brain tumors. The two primary tools for resolving segmentation issues are historical context and artificial intelligence.

Challenges

The automated differentiation of gliomas is a challenging issue. Brain tumors differ in location, size, and shape from one patient to the next, as shown by data from three-dimensional magnetic resonance imaging scans. On many occasions, tumor margins are not uniform. The majority of edge-based methods experience this issue. The notoriously difficult task of analyzing MRI data pertaining to brain malignancies is well-known. Variations in MRI equipment and methodology might cause factors like intensity biases to affect individual picture slices to different degrees. The multiplicity of approaches has exacerbated the problem of tumor subregion distinction.

BRATSDataset

Comparing traditional and cutting-edge segmentation methods for brain tumors is difficult. Because of the worldwide BRATS standard for automated brain tumor segmentation, glioma

segmentation algorithms may be reviewed and compared objectivity. The BRATS training set consists of 274 MRI images of gliomas, both high- and low-grade, acquired using different modalities. The collection includes segments that can be used as verifiable ground truth. The results of the test include 110 scans in all. No one has a clue as to the source or criteria for these scans. Online access is required to view the test results. The method takes into account the tumor's activity, overall dimensions, and the size of the tumor core (excluding edema). The outcomes are shown using well-established indices like Dice Score, Sensitivity (the rate of true positives), and Specificity. The sole important component is the result of the dice roll. The letters P1 denote the sites of tumors.

As a ground-truth approach, T2 (T1) is recommended for tumor area definition. An online tool is used to determine the dice scores for the area.

$$Dice(P, T) = \frac{P_1 \Delta T_1}{(|P_1| + |T_1|)/2}$$

The letter A represents logical processes, while the pipe sign (|.|) indicates voxels.

Types of Automatic Brain Tumor Segmentation Methods

Brain malignancies can be independently classified using discriminators or generators. Methods were the center of much discussion. The most effective automated techniques used different classification approaches. Differentiation algorithms facilitate the connection between illusion and reality. Priority should be given to feature extraction and selection. For suspended learning to work, copious quantities of accurate ground truth data are required. To generate probabilistic models, generative techniques are used to combine the sizes and locations of normal tissue. Atlases of healthy tissue are required to pinpoint the exact locations of dispersed growth components. Generating random models using our abilities is challenging. The automated method developed by Kuwon et al. was utilized to generate the high-quality generative model.

3. DEEPLARNING

Designs that incorporate both snow and rain often make use of multi-layer neural networks. Modern self-learning algorithms can see intricate visual patterns and traits, in contrast to their ancient Greek and Latin predecessors. Findings from massive data sets can be useful in many different contexts. Thanks to the rapid advancements in GPU processing, deep learning is now within reach. In order for deep learning to pick up on nuances, it trains on millions of images. Thanks to deep learning, several fields have achieved great strides, including search, picture identification, voice recognition, gene-phenotype association, and patient progression data. Deep Boltzmann machines, autoencoders, convolutional neural networks (CNNs), and deep neural networks are examples of advanced designs in deep learning. Convolutional Neural Networks (CNNs) are used to classify and organize images.

In 1989, CNN debuted as a cable news network. Many people were interested in deep CNNs since they won the 2012 ImageNet competition. Convolutional Neural Networks performed better than competing computational methods when tested on a dataset consisting of one million images from 1,000 unique sources. A hundred-layer convolutional neural network (CNN) contains millions of weights and billions of inter-neuronal connections. Activation, classification, pooling, and fully coupled convolution make up CNN's standard layers. A

technique called convolutional layers with dynamic image kernels is used to construct feature maps. The output of a convolutional layer is reduced when a pooling layer is added underneath it. Select the region with the highest or lowest number to advance to the next round. Activation functions such as Leaky ReLU and Rectified Linear Unit (ReLU) have multiple applications. By employing the ReLU nonlinear activation function, negative inputs are rendered null and positive outputs are generated. Predicting inputs is the job of convolutional neural networks (CNNs), which employ a loss function such as cross-entropy loss to transform scores from earlier layers into a multinomial distribution across labels. Optimal network design is achieved by minimizing a loss function that evaluates the discrepancy between real labels and expectations. This function accounts for the regularization restrictions. Figure 2 depicts the backpropagation phase of SGD, which, to attain convergence, alters the network weights.

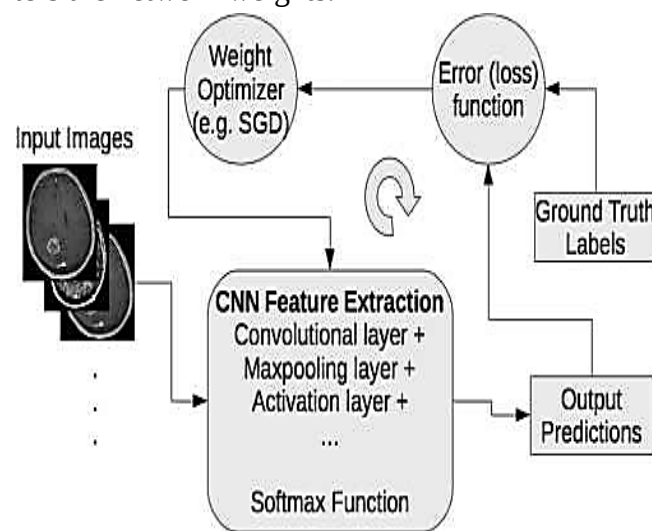

Figure 2: A schematic of the CNN training program.

When applied to biological picture segmentation and object recognition, CNNs yield remarkable improvements. Convolutional neural networks (CNNs) can learn complicated and representative data features autonomously, in contrast to conventional classification methods that require human input and feature engineering. To segment brain tumors, Convolutional Neural Networks (CNNs) rely on network architecture rather than image processing techniques.

Convolutional Neural Networks (CNNs) can extract complicated visual patch information because to its adjustable convolutional filters and targeted subsampling. Although CNN-based brain tumor segmentation algorithms are marginalized, they produce state-of-the-art results. Table 1 compares and contrasts deep learning with conventional glioma segmentation methods. In their three-dimensional convolutional neural network (CNN), Urban et al. identify gliomas in magnetic resonance imaging (MRI) data by utilizing several signals. We used voxel data from brain MRI to make multimodal 3D patches. With these patches, CNNs can determine which cubes have the most important voxel tissues.

Investigation of magnetic resonance imaging (MRI) techniques and data on three-dimensional spatial intensity. Convolutional Neural Networks (CNNs) are able to analyze input in four dimensions. Despite its increased complexity, high-dimensional processing accurately represents three-dimensional biological structures. setting up two architecture-

centric networks.

Central Neural Networks (CNNs) are the first model to have four layers. The input layer consists of fifteen three-dimensional filters that span 53 dimensions. The MRI mode is represented by the fourth digit, which is $5 \times 5 \times 5 \times 4$. The 53-dimensional filters and a list of subfilters for each of them are contained in the buried layers. Each subterranean layer contains twenty-five filters. Six sensors are employed by the last softmax layer for tissue classification.

The outcomes of the probability study are displayed in Figure 3. The hidden layer of the secondary network consists of forty filters with a size of 53. Produce and oversee pertinent data. The BRATS dice scores for the core, active tumor, and total tumor of the two proposed networks were 77%, 73%, and 87%, respectively.

Instead of employing Urban's high-dimensional method, Zikic et al. used 2D-CNN models to segment 4D brain lesions in Task 28. This approach simplifies and speeds up the creation of convolutional neural networks with high dimensionality.

You can think of the three-dimensional input patches as a collection of two-dimensional patches with four channels apiece, where d_3 has twice as many channels as d_2 and d_1 and d_2 and $4d_3$ are the dimensions of the three-dimensional input patches. Each modality's segment is processed in this way by a 2D-CNN. A 2D-CNN consists of a fully connected layer, a max-pooling layer, an intermediary softmax layer, two convolutional layers (each with 64 filters), and a convolutional layer.

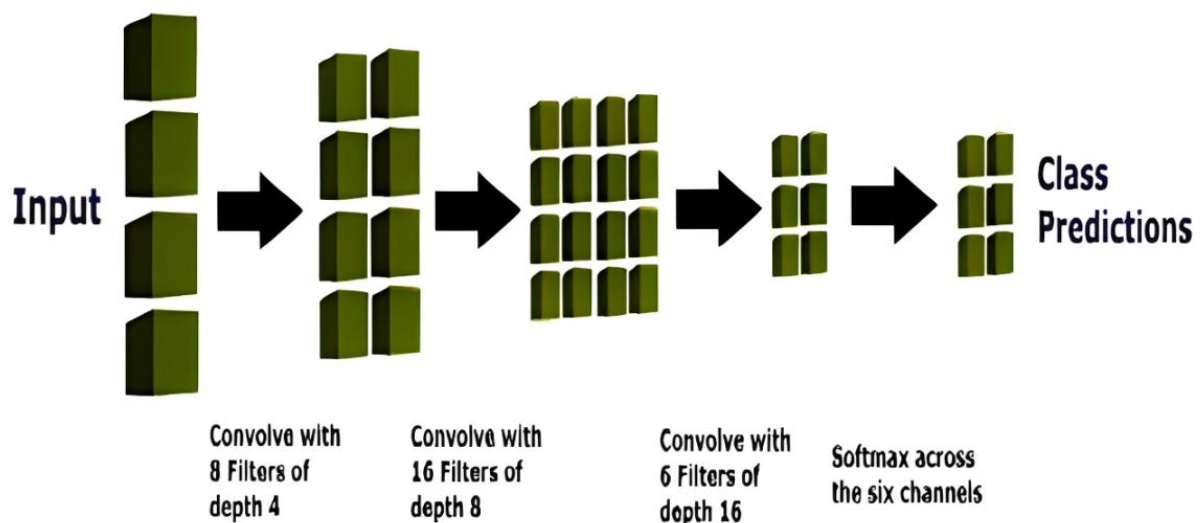

Fig.3. This image depicts how 3D CNNs differentiate between different types of brain tumors.

Using the hyperbolic tangent function as the nonlinearity term in the framework developed by Urban et al., this approach eliminates the need for post-processing. The active component, core, and tumor region all achieved BRATS scores of 69%, 73.6%, and 83.7%, respectively. Because of the limited number of participants, the previous claims may have been incorrect. Reference 29 mentions the cascaded two-pathway CNN as another innovative method. Using a cascaded convolutional neural network (CNN) in conjunction with magnetic resonance imaging (MRI) allows for the simultaneous elimination of smaller and bigger components,

allowing for the analysis of both local features and the anatomy of the brain. A focus point measuring 33×33 pixels is used in every MRI variant. regional transportation facilities. During the journey, 65x65 pixel segments are removed.

The label on the middle pixel determines how patches are categorized. Using multiple modalities, a convolutional neural network processes $65 \times 65 \times 4$ two-dimensional global input areas. Each tile in the final product is five units in size, and there are 33 rows of them. Processed and generated segments with dimensions of $33 \times 33 \times 4$ by dual-pathway convolutional neural networks.

The alternative CNN makes use of 7×7 layers, while the original model made use of 13×13 convolutional layers. We present a CNN system that uses two cascading pathways. Cascaded convolutional neural networks can take many distinct forms. A creative architectural methodology and a dual-phase training technique are used to balance the classes. We begin cascaded CNN training after we equalize the distribution of courses.

The second step is to train the CNN to use a more accurate visual distribution. Using post-processing, you may get the most out of your nonlinear and interrelated components. Overall, 79% of BRATS patients died in the nucleus, 73% in the tumor's active region, and 88% in the tumor's surrounding tissue. Writers with comparable voices chart two linked courses.

The use of advanced convolutional neural networks is explored in the context of brain tumor segmentation. Tiny 3×3 filters enhance convolutional layers. This technique increases the number of convolutional layers without decreasing the effective receptive field of the bigger filters. Filters with a smaller footprint tend to be denser, lighter, and more nonlinear. It reduces overfitting.

Modify the rectified linear unit (ReLU) to make the defective rectifier linear unit. It works well for activation that is not linear. The proposed CNN has eleven layers, three of which are convolutional and six of which are fully connected. Two maximum-pooling layers divide the connection layers into three-block units. A BRATS mortality rate of 88% was achieved by the tumor region, an 83% rate by the tumor core, and a 77% rate by the active tumor using this CNN.

The most effective methods for preprocessing are threshold-based cluster elimination, intensity normalization after intensity bias correction, and input patch augmentation.

Most approaches to glioma segmentation use a combination of convolutional neural networks and clustering or classification techniques. Deep neural networks (DNNs)³² can organize localized predictions. The core voxels of the raw picture patch should not be classified using CNNs, but rather with brain tissue. Using this method, label segments can be extracted from ground truth images. The K-means algorithm is used to group labelled areas into N distinct clusters. Together, these collections form an N-by-N label patch dictionary. The 2D CNN is used for multimodal picture fragment classification. The overall tumor, tumor core, and active tumor all achieved BRATS dice scores of 83%, 75%, and 77%, respectively, using this segmentation method. Subsequently, Rao et al. (33) removed multi-plane bands from each pixel. For the purpose of training four convolutional neural networks, several MRI datasets were utilized. Integrating the outputs of CNN's last hidden layer creates feature maps for random forest classifiers.

Training, Validation and Evaluation

Machine learning datasets are usually divided into three sections: test, validation, and training. Use example data for teaching, evaluating, and grading algorithm improvement. Avoid leaving any data out when using leave-one-out, five-fold, or ten-fold cross-validation on big datasets. For k-fold cross-validation, the dataset is randomly partitioned into k equal-sized pieces.

The methodology was assessed with the use of k components and validation data. The k-1 residual components constitute the training data. Typically, training entails gaining practical knowledge while being supervised. In order to categorize brain lesions or structures, specialists in the field must first define them. Although it is subjective and takes a lot of time, this method is used to instruct and evaluate students.

Mazzara et al. (year) discovered intra-expert variability of 20-15% and inter-expert variability of 28-12% in brain tumor picture segmentation. Methods for fusing labels, like STAPLE, employ multiple expert segmentations to lessen the impact of noise. Pathology and biopsies are the gold standards for identifying and categorizing brain lesions.

When taking a look at a new deep learning method for a certain problem, make sure to compare it to the usual. When assessing algorithms, similarity measures and other types of samples are utilized.

The difficulty in judging algorithmic efficacy is heightened by this. With this knowledge in hand, open-source datasets for the objective assessment of brain imaging techniques have been created. A multiple sclerosis lesion segmentation competition was held during the 2008 MICCAI workshop using an initial dataset.

At <https://www.nitrc.org/projects/msseg>, you can find the challenge dataset. Consequently, both the training data and the ground truth are made public. The organizers are the only ones with access to the test dataset, and the ground truth is not revealed.

The second approach improves comparative objectivity while decreasing overfitting. There have been more datasets produced since then that cover the same ground. Among the publicly available brain MRI datasets are ones for segmenting brain tumors (BRATS), ischemic stroke lesion segmentation (ISLES), multiple sclerosis (MSSEG), mild traumatic brain injury outcome prediction (mTOP), and neonatal brain (NeoBrainS12).

4. IMPLEMENTATIONDETAILS

We make use of the Pylearn2 package to accomplish this. Known as PyLearn2, it is an open-source machine learning framework that prioritizes deep learning. Support for GPU acceleration is available for deep learning. We skipped preprocessing since CNNs locate relevant features so fast. We followed the same preprocessing procedures as the 2013 BRATS winners, Tustison et al. There are three stages to preprocessing. The first step is to remove the top and bottom one percent of intensities. T1 and T1C modalities are corrected using N4ITK bias correction. The input channel data is adjusted by dividing the standard deviation by the mean.

Predictions informed the use of a basic connected component technique to extract flat blobs from light brain regions adjacent to the skull. The hyperparameters of the design, including the kernel, maximum layer pooling size, and the number of layers, are illustrated in Figure 3. Cross-validation and grid search utilizing better hyperparameters.

After adjusting the hyperparameters, the model performed best on the validation set. When taking Stride 1, maximum pooling is always used. It is important to ensure that every pixel is precise while producing image predictions. In reality, accuracy is unaffected by global path max pooling. When feature translations were added to architectural layers or convolutional blocks, the model's capability remained unchanged.

With the exception of the softmax layer and the labeled frequency log, all biases are set to zero. To randomly initialize the kernels, we use $U(0.005, 0.005)$. On a graphics card like the NVIDIA Titan Black, training the Two Path CNN model takes three minutes per epoch.

To maximize computational efficiency, our programs are executed on a GPU. Calculations are expedited during testing by use of the output layer's convolutionality. Giving the full picture instead of cropping it accomplishes this. We use extended convolutions to provide picture labeling probabilities at all levels ($Y_{ij}|X$). Separate the Titan black card brains using the Two Path CNN model in about 25 seconds. This is 45 times quicker than the brain digesting each pixel patch separately. The MFCascadeCNN, Local Cascade, and Input Cascade CNN models provide weather predictions in 1.5, 1.7, and 3 minutes, respectively.

5. EXPERIMENTS AND RESULTS

At the MICCAI conference, researchers showcased experiments that utilized BRATS patient data. Within the BRATS dataset, you will find three subgroups. The test dataset consists of 10 cases, the leaderboard dataset of twenty-five instances, and the training dataset of thirty patient cases with pixel-accurate ground truth data—twenty high-grade and ten low-grade cancers. The test dataset and leaderboard do not contain any true data. Every brain in the sample has the same orientation. No brain processes more than four sequences at once: T1, T1C, T2, and FLAIR. During brain training, segmentation is done using the following categories: non-tumor, necrosis, edema, non-enhancing tumor, and enhancing tumor.

A total of 3.2 million areas are considered healthy, whereas 2.2 million are considered timid (and so contain all four sub-tumor kinds). We select 2D segments because the MRI volumes in the dataset have missing anisotropic resolution and uneven third-dimensional spacing. We tried to incorporate 3D data by either using the third dimension as extra input channels or by selecting orthogonal segments from each view to find the intersection center pixel. Nevertheless, this greatly reduced the algorithm's efficiency. To check how well the model did on the test set, upload the segmentation results to the BRATS online assessment system. The online data shows the tumor structures of three distinct tumor regions. New developments are being propelled by therapeutic uses. According to Menze et al., there are three types of tumor locations: complete (including all four structures), core tumor (excluding "edema"), and enhancing (including structures that are "enhanced tumor").

$$Dice(P, T) = \frac{|P_1 \Delta T_1|}{(|P_1| + |T_1|)/2}$$

$$Sensitivity(P, T) = \frac{|P_1 \Delta T_1|}{|T_1|}$$

$$Specificity(P, T) = \frac{|P_0 \Delta T_0|}{|T_0|}$$

Formulas T for ground truth labeling and P for model predictions are used to produce the metrics of sensitivity, specificity, and dice (equivalent to F-measure) for each tumor location.

In the tumor area, T0 and T1 represent the predicted positive and negative voxels, respectively. We can write P0 as P1. The digital assessment system rates and evaluates each method. We present techniques for the BRATS challenge and some unpublished methods without citations.

6. CONCLUSION

Quantitative brain MRI has been substantially enhanced by deep learning algorithms, but a universal solution that is immune to variations in scanners and institutions is still elusive. Large data sets present a challenge for supervised learning deep learning models that require human-annotated ground truth labels, and preprocessing, post-processing, and initialization all significantly affect deep learning's effectiveness. We need deep learning models that can train unsupervisedly without ground truth and can withstand oscillations in brain MRI data. If data augmentation methods are comparable to those used for brain MRI data, then having an excess of data might not be essential. Researchers in the field of brain imaging might save time and effort by utilizing high-performing deep learning models trained on MRI scans of both healthy and sick brains.

REFERENCES

- [1]. Y. LeCun, Y. Bengio, and G. Hinton, BDeeplearning,^ Nature, vol. 521, no. 7553, pp. 436–444, 2015.
- [2]. Lin D, Vasilakos AV, Tang Y, Yao Y: Neural networks for computer-aided diagnosis in medicine: A review. Neuro computing
- [3]. 216:700–708, 2016
- [4]. Kooi T et al.: Large scale deep learning for computer aided detection of mammographic lesions. Med. Image Anal. 35:303–312,
- [5]. 2017
- [6]. Cheng J-Z et al.: Computer-aided diagnosis with deep learning architecture: Applications to breast lesions in US images and pulmonary nodules in CT scans. Sci. Rep. 6:24454, 2016
- [7]. Litjens G et al.: Deep learning as a tool for increased accuracy and efficiency of histopathological diagnosis. Sci. Rep. 6:26286,
- [8]. 2016
- [9]. Menze B, et al. The Multimodal brain tumor image segmentation benchmark (brats). IEEE Trans Med Imaging 2015; 34(10):1993- 2024.
- [10]. Gordillo N, Montseny E, Sobrevilla P. State of the art survey on MRI brain tumor segmentation. Magn Reson Imaging 2013; 31(8):1426–38.
- [11]. Bauer S, Wiest R, Nolte L, Reyes M. A survey of MRI-based medical image analysis for brain tumor studies. Phys Med Biol.2013;58:97-129.
- [12]. Liu J, Wang J, Wu F, Liu T, Pan Y. A survey of MRI-based brain tumor segmentation methods. Tsinghua Science and Technology 2014;19(6):578-595.
- [13]. Angelini E D, Clatz O, Mandonnet E, Konukoglu E, Capelle L, Duffau H. Glioma dynamics and computational models: a review of
- [14]. segmentation, registration, and in silico growth algorithms and their clinical applications. Curr. Med. Imaging 2007; 3: 262–76.